## **Tikrit University**

# **College of Nursing**

# **Basic Nursing Sciences**



Second Year - 2023-2024

Microbiology

**Echinococcus granulosus** 

By: lecturer

Dr. Huda Dhamin Abd Al-jabar

#### **Echinococcus granulosus**

### **General Properties:**

**Common name**: Dog tape worm, hydatid tape worm.

**Disease:** Echinococcosis, hyatid cyst, hyatid disease, hyatidosis.

**Habitat**: 1. liver and lungs (Man) larval form

2. small intestine (dog and other canines) Adult worm

**Intermediate host:** Sheep and other herbivores.

Accidental intermediate host: Human.

**Definitive host:** Dogs or wild canine.

#### **Body region:**

1. Scolex (Head): The hold fast organ

2. Neck: Posterior to the scolex.

3. Stobilla: (short) The main bulk, made up of proglottids.

Stages: Adult worm, Egg, Larva (Hydatid Cysts larval stages).

**Infective stage**: Embrocated egg.

Diagnostic stages: scolices, daughter cysts, brood capsules, or hydatid sand.

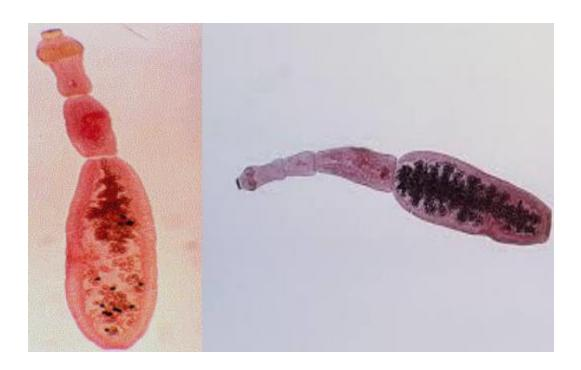

#### **Adult Worm**

### **Characteries Echinococcus granulosus**

- -Length, Body shape up to 6 mm long, ribbon-like
- -Scolex shape pyriform in shape
- -rostellum with 28 to 50hooks in 2 rows, 4 suckers.
- -Strobila Short with neck ,one immature ,one mature and one or two gravid proglottids
- -Mature segment: with male and female genital organ, male with 45-

65 testes.

Gravid segment measures more than half the total length of the whole tape worm with sac like uterus.

# Egg

- -Shape & Size range spherical, 31-40 -m in diameter
- -Other feature Outer shell surround ---- with radially striated embryophore (inner shell) Hexacanth embryo.

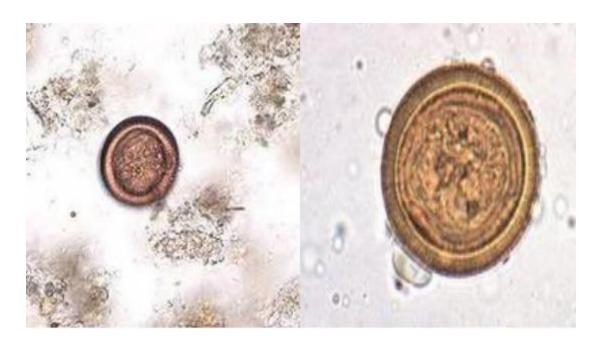

### Larval stage (Hydatid cyst)

- -Protective coverings Cyst wall; multiple laminated germinal tissue layers
- -Basic cyst makeup Fluid-filled bladder
- -Structures that arise from inner germinal layer: Daughter cysts, Brood capsules
- -Other possible structures present: Hydatid sand

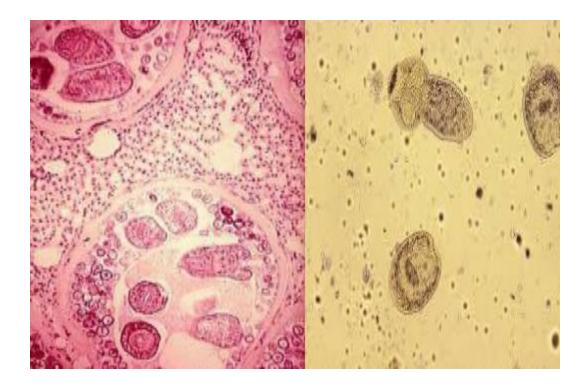

## **Laboratory Diagnosis:**

### • Imagery

Hydatids are found during X-radiography, ultrasonography.

#### • Immunodiagnostic techniques

Generally less sensitive then imagery

### • Microscopy

Fluid aspirated from hydatid cyst will show many protoscolices

### Life cycle:

Echinococcus granulosus is a cestode whose life cycle involves dogs and other canids, as definitive hosts for the intestinal tapeworm, as well as domestic and wild ungulates as intermediate hosts for the tissue-invading metacestode (larval) stage.

