Tikrit University

College of Nursing

Basic Nursing Sciences



Second Year - 2023-2024

Microbiology

Trematoda and nematoda class

By: lecturer

Dr. Huda Dhamin Abd Al-jabar

Trematoda class

Fasciola hepatica (Sheep liver fluke)

General	1 Toperties.	

General Properties

☐ Common name: sheep liver fluke.
☐ Diseases: fascioliasis, sheep liver rot.
☐ Habitat: Large bile ducts & gall bladder.
☐ Final Host: sheep, goats & occasionally man.
☐ Intermediate Host: Snail.
☐ Stages: Adult worm, Egg, miracidium, sporocyst, cercariae, Metacercariae.
☐ Infective stage: Metacercaria
☐ Diagnostic stages: Embronated egg

Morphology:

Adult worm It is large in size, flat leaf-shaped fluke measuring 30 mm long and 15 mm broad, gray or brown in color. It has a conical projection anteriorly containing an oral sucker and is rounded posteriorly.

The adult worm lives in the biliary tract of the definitive host for many years about 5 years in sheep and 10 years in humans.

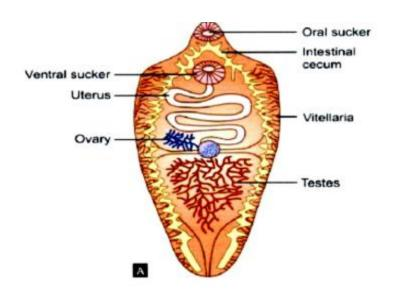

Laboratory Diagnosis:

- 1-Stool microscopy: Demonstration of eggs in feces or aspirated bile from duodenum is the best method of diagnosis. Eggs of F. hepatica and F. buski are indistinguishable.
- 2-Blood picture: It reveals eosinophilia.
- 3-Serodiagnosis: Serological tests such as immunofluorescence, ELISA, immunoelectrophoresis and complement fixation are helpful in lightly infected individuals for detection of specific antibody. ELISA becomes positive within 2 weeks of infection and is negative after treatment. In chronic fascioliasis, Fasciola coproantigen may be detected in stool.
- 4-Imaging: Ultrasonography, computed tomography (CT) scan, endoscopic retrograde cholangiopancreatography (ERCP) and percutaneous cholangiography may be helpful in diagnosis.

Egg and adult of Fasciola hepatica

Egg: large , shaped-like hens egg (130-140)-- μ -m by (80-85) μ m—, thin transparent shell, small operculum at one end & are unembryonated when evacuated in the hosts feces . yellowish – brown in color.

Laboratory Diagnosis:

- ☐ The specimen choice for recovery of the eggs of Fasciolopsis buski is stool.
- ☐ Other methodologies available for the detection of Fasciola include the

Enterotest, ELISA, and gel diffusion.

Class Nematoda

A- Ascaris Iumbricoides (Round worm)

☐ General Properties :

- ☐ Common name : large intestinal roundworm ,round worm of man.
- $\hfill\Box$ Diseases : ascariasis , round worm infection . $\hfill\Box$ Habitat : large intestine
- $\hfill\Box$ Stages : Adult worm , Egg , Larva .
- $\hfill\Box$ Infective stage : Embronated egg and larva .
- ☐ Diagnostic stages : Embronated egg

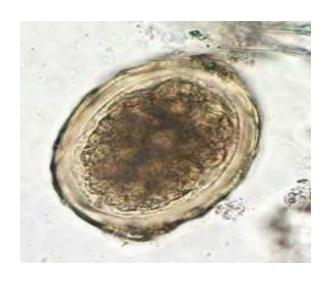



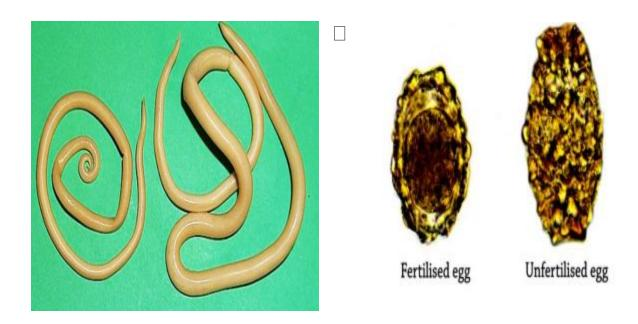

Laboratory Diagnosis:

- 1- General stool examination to see eggs , adult worm may be recovered in several specimen types .
- 2- Enzyme linked immunosorbent assay (ELISA) is also available .

B. Entrobius vermicularis (Pin Worm)

☐ General Properties :

 \square Common name : Pinworm , seat worm .

 $\hfill\Box$ Diseases : enterobiasis , pinworm infection .

☐ Habitat : small intestine

 $\hfill\Box$ Stages : Adult worm , Egg , Larva .

 \square Infective stage : Embronated egg .

 $\hfill\Box$ Diagnostic stages : Embronated egg

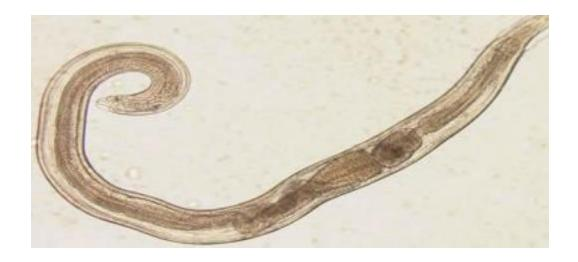

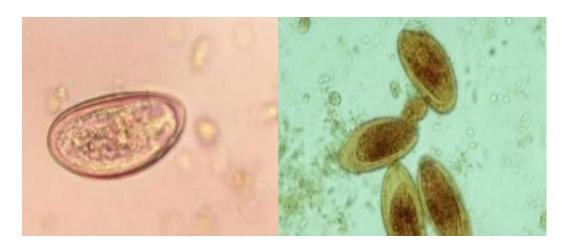

Laboratory Diagnosis:

- 1) The eggs are recovered from perianal skin by using cellophane tape technique and examined microscopically.
- 2) The technique preferably done at night or in the early morning before bathing.