Tikrit University

College of Nursing

Basic Nursing Sciences



First Year - 2023-2024

Anatomy

Gastrointestinal tract(GIT)

Prof.Dr. Abdul-Jabbar Al-Samarrae

Gastrointestinal tract(GIT)

- Organs of the gastrointestinal tract include:
- 1. Oral cavity (Mouth)
- 2. Most Pharynx (throat)
- 3. Esophagus
- 4. Stomach
- 5. Small intestine
- 6. Large intestine
 - The accessory digestive organs
 - 1. Salivary glands
 - 2. Pancreas
 - 3. Liver and gallbladder

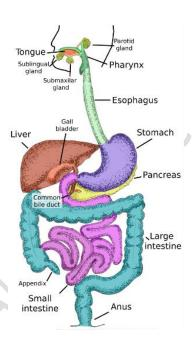

1-Oral cavity (Mouth).

- **❖** Entrance to the GIT
- boundaries:

Anteriorly: lips

laterally: cheeksFloor: tongue

Roof:palate

- The oral cavity is divided into two parts:
 - 1) vestibule: between the cheeks and the teeth

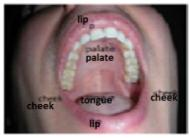

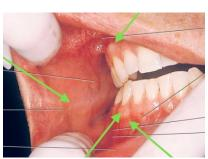

2) oral cavity proper: which is the region medial to the teeth that houses the tongue

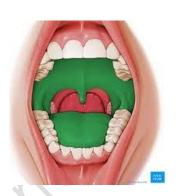

2.Pharynx (throat)

- it is wide muscular tube [12 cm long
- it divides into three parts according to its position:
 - 1. Nasal part [posterior to the nasal cavity]
 - 2. Oral part [posterior to the oral cavity]
 - 3. Laryngeal part [posterior to the larynx]

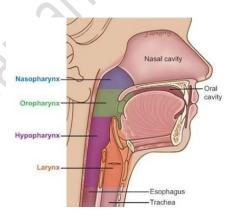

3-Esophagus

- **❖** The esophagus is a muscular tube that starts as the continuation of the pharynx and ends in the stomach.
- ❖ about 25 cm lone
- it lies behind the trachea and heart
- The esophagus is divided into three parts:
 - 1. Cervical oesophagus: runs in the neck
 - 2. Thoracic esophagua :runs in the thoracic cavity
 - 3. <u>Abdominal esophagus</u>: runs in the abdomen
- site of constriction
 - 1) at its beginning
 - 2) at its crossing by arch of aorta
 - 3) at its termination

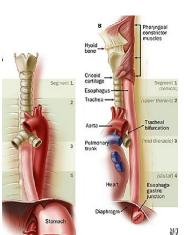

4-stomach:

- ❖ It is a J shape organ
- It occupies part of following
 - 1) Epigastric
 - 2) Left hypochonderium
 - 3) Umbilical

❖ Parts of stomach

- 1) Fundus
- 2) Body
- 3) Pyloric part
- ❖ Border (two)
 - 1) Lesser curvature
 - 2) Great curvature
- **☆** Wall (two)
 - 1) Anterior wall
 - 2) Posterior wall

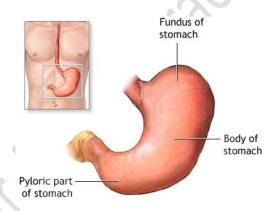

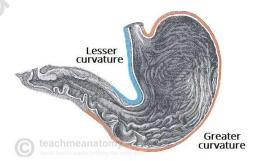

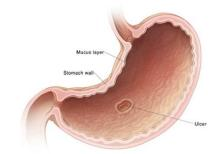

❖ Relations:

a) Posteriorly: the pancreas.

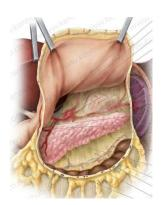

b) Anteriorly :left lobe of the liver

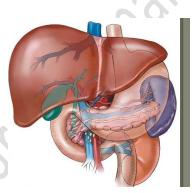

5.small intestine

- o <u>length</u>: is about 6 meters
- <u>Diameter:</u> average 2.5 cm
- Parts: The small intestine consists of three parts.
 - a) the duodenum
 - b) The jejunum.
 - c) The ileum

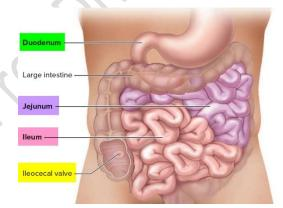

5

6.large intestine,

- o Length :about 1.5 meter long
- o Diameter: average 5.8 cm
- o Parts: consisting typically of four regions:
 - 1) the cecum
 - 2) the Colon :consists of
 - a) ascending colon on the right side of abdominal cavity
 - b) transverse colon
 - c) descending colon on the left side of abdominal cavity
 - d) sigmoid colon
 - 3) rectum
 - 4) anus.
 - 5)

* appendix

- is a finger-like,
- blind-ended tube
- connected to the cecum
- located in the lower right quadrant of the abdomen,



